Anterior Pharyngeal Bulb

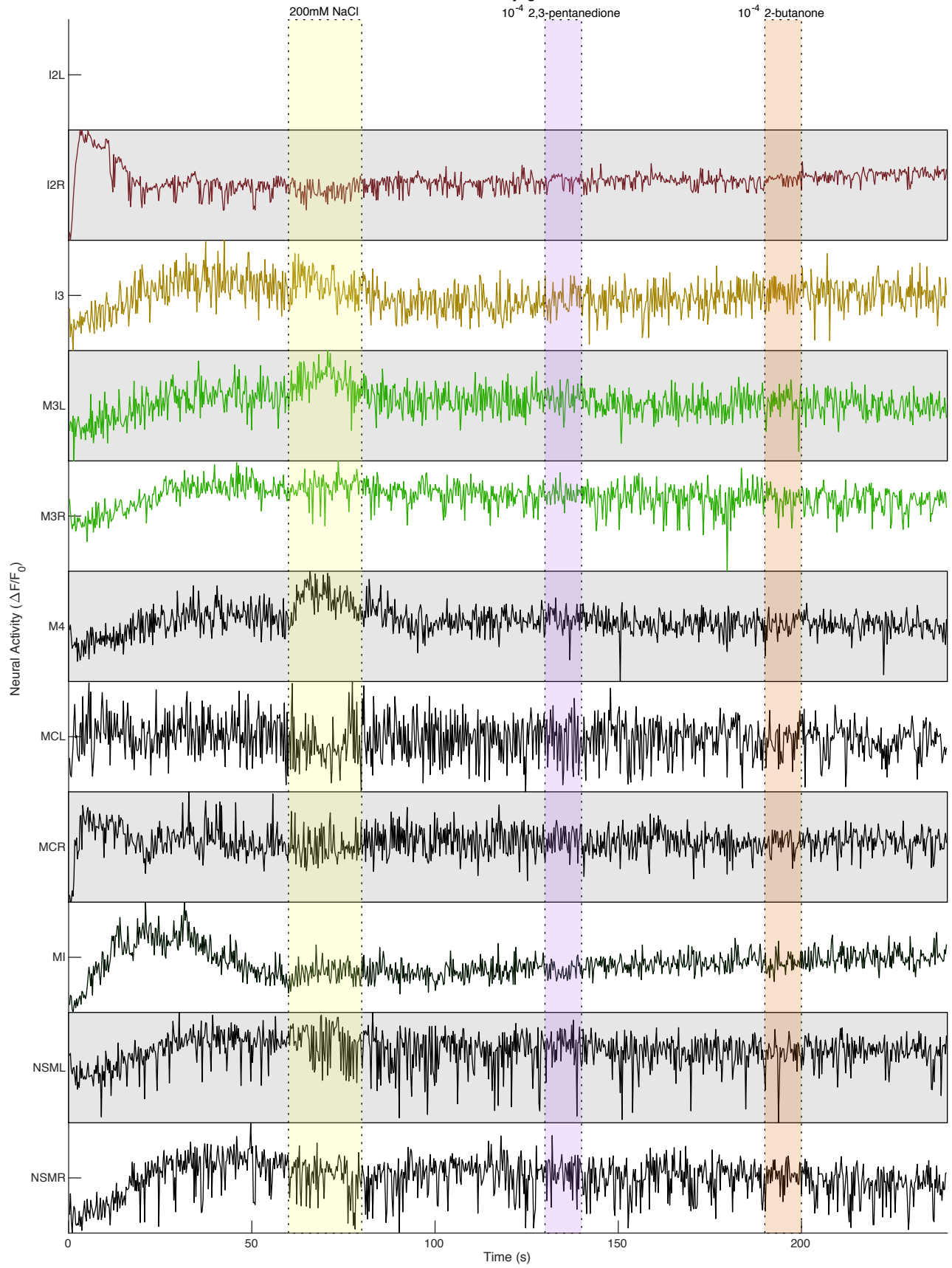

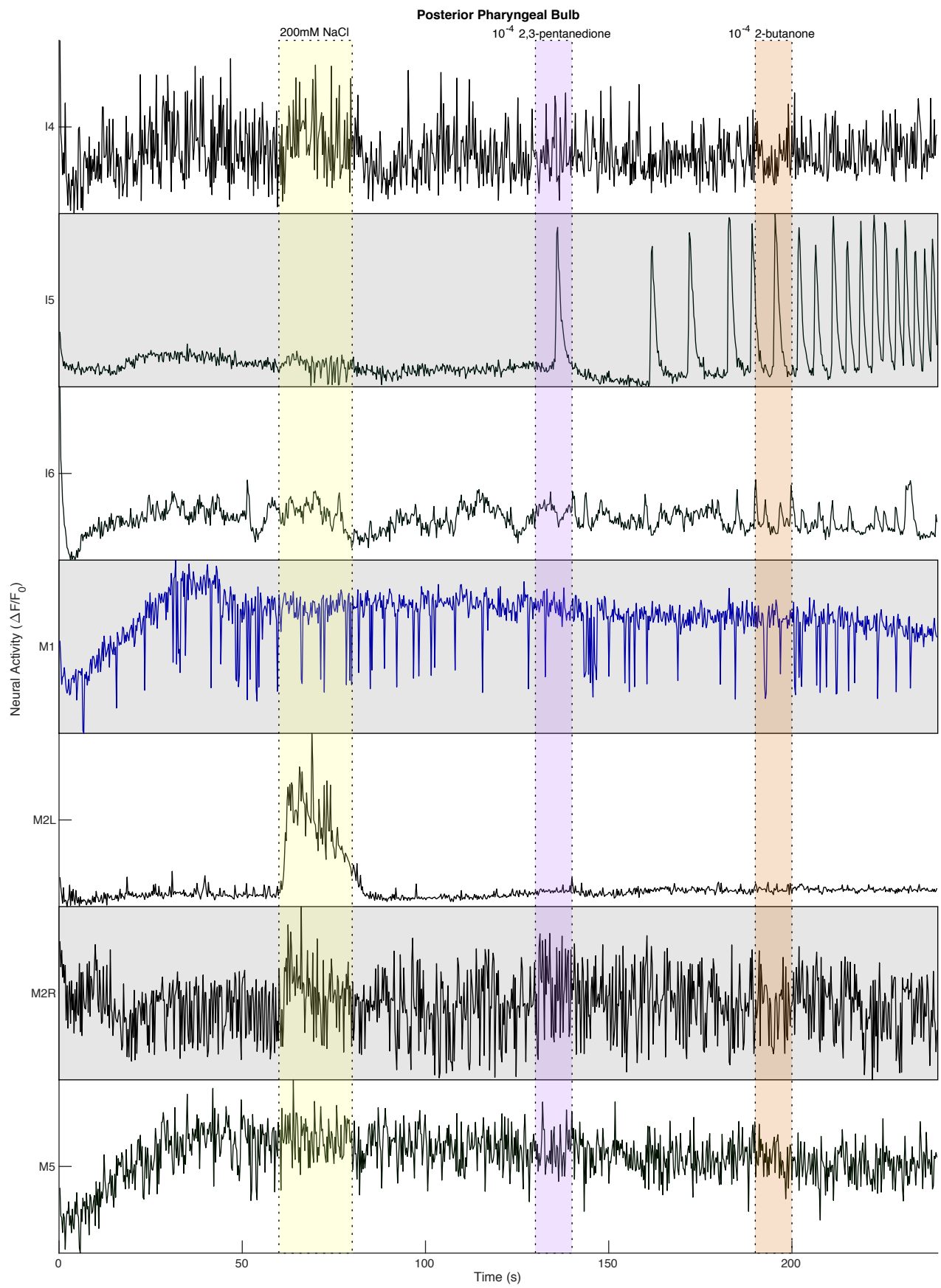

### Anterior Ganglion (Left)



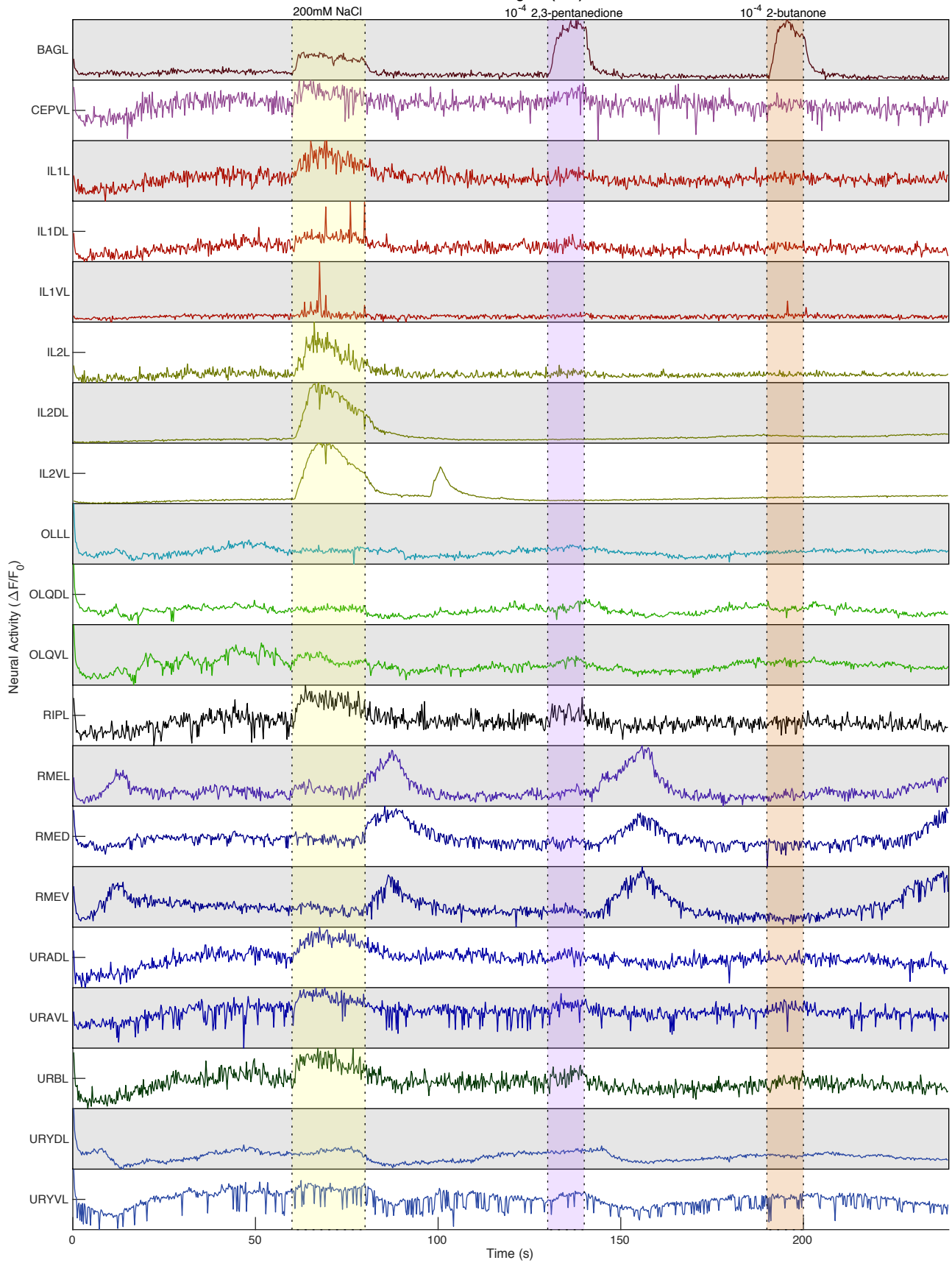

Anterior Ganglion (Right)



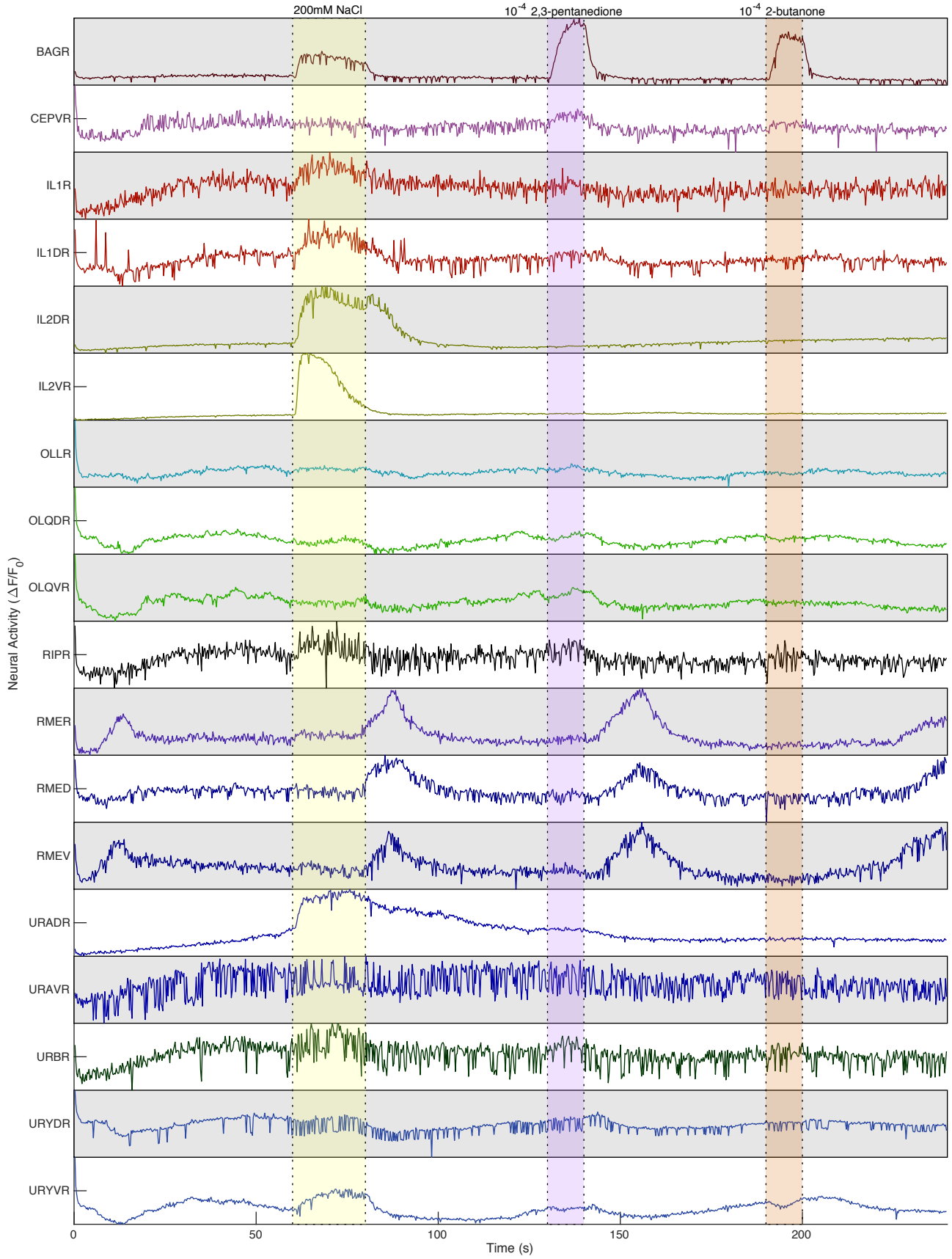

Dorsal Ganglion

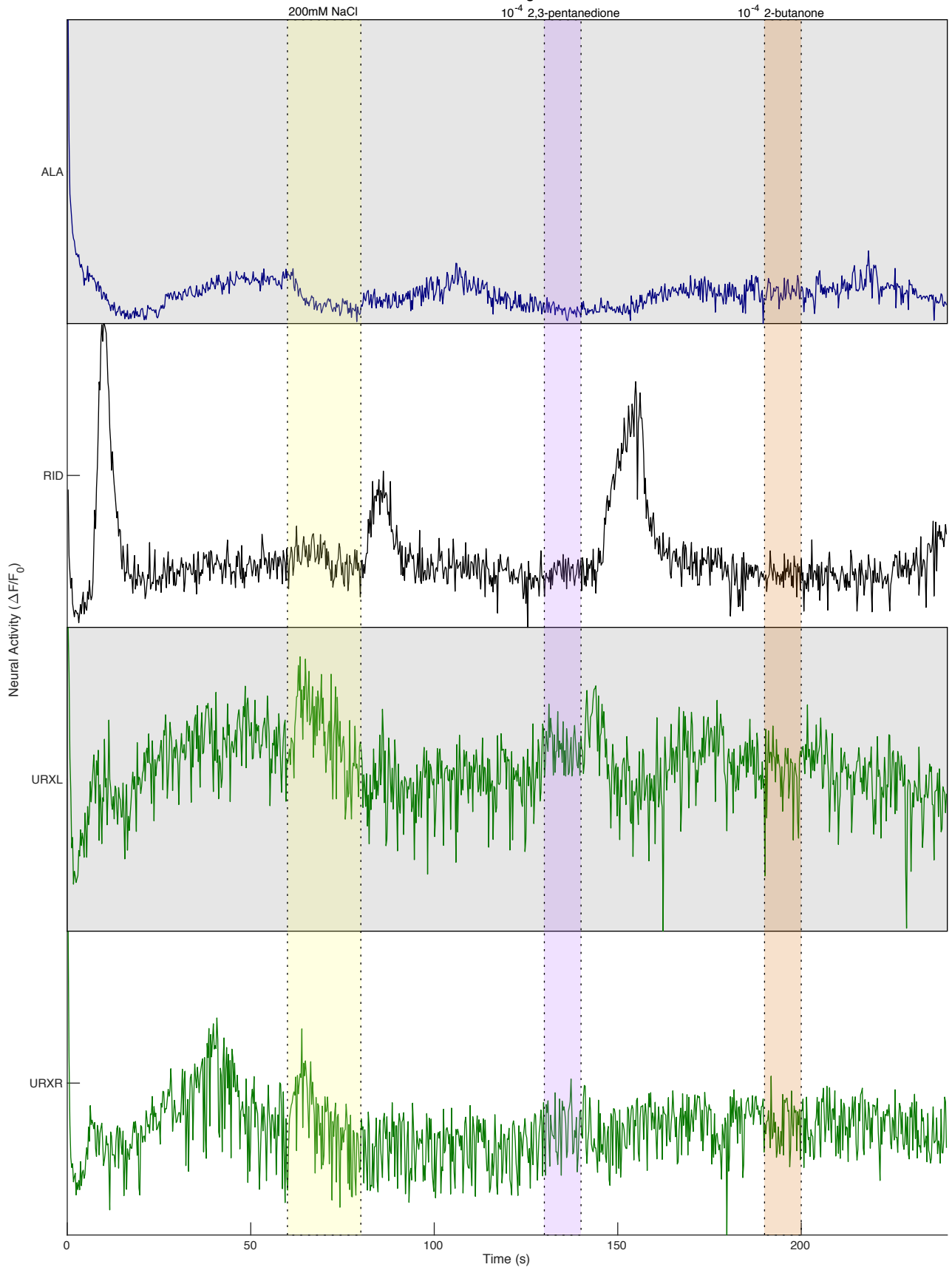

Lateral Ganglion (Left)





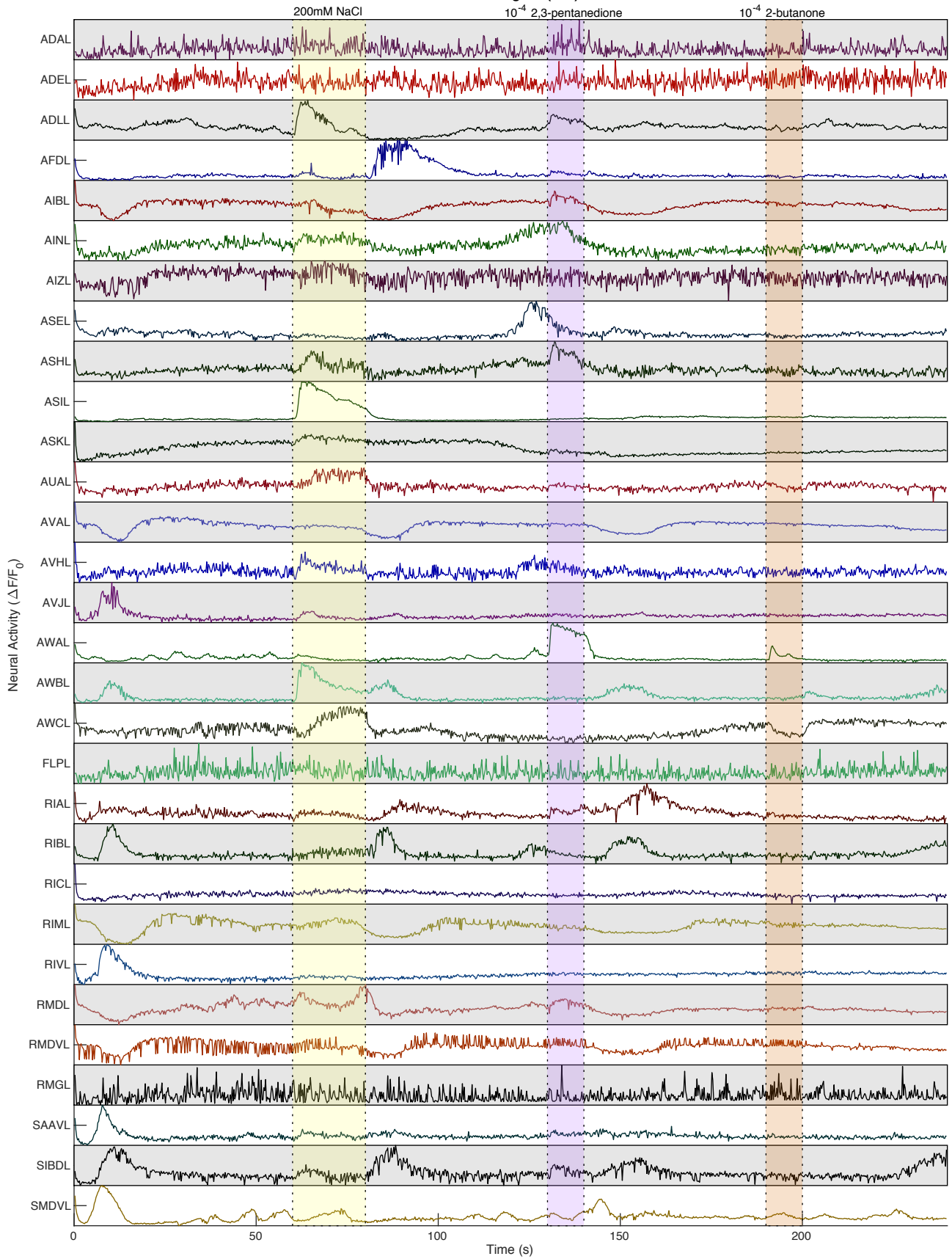

Lateral Ganglion (Right)



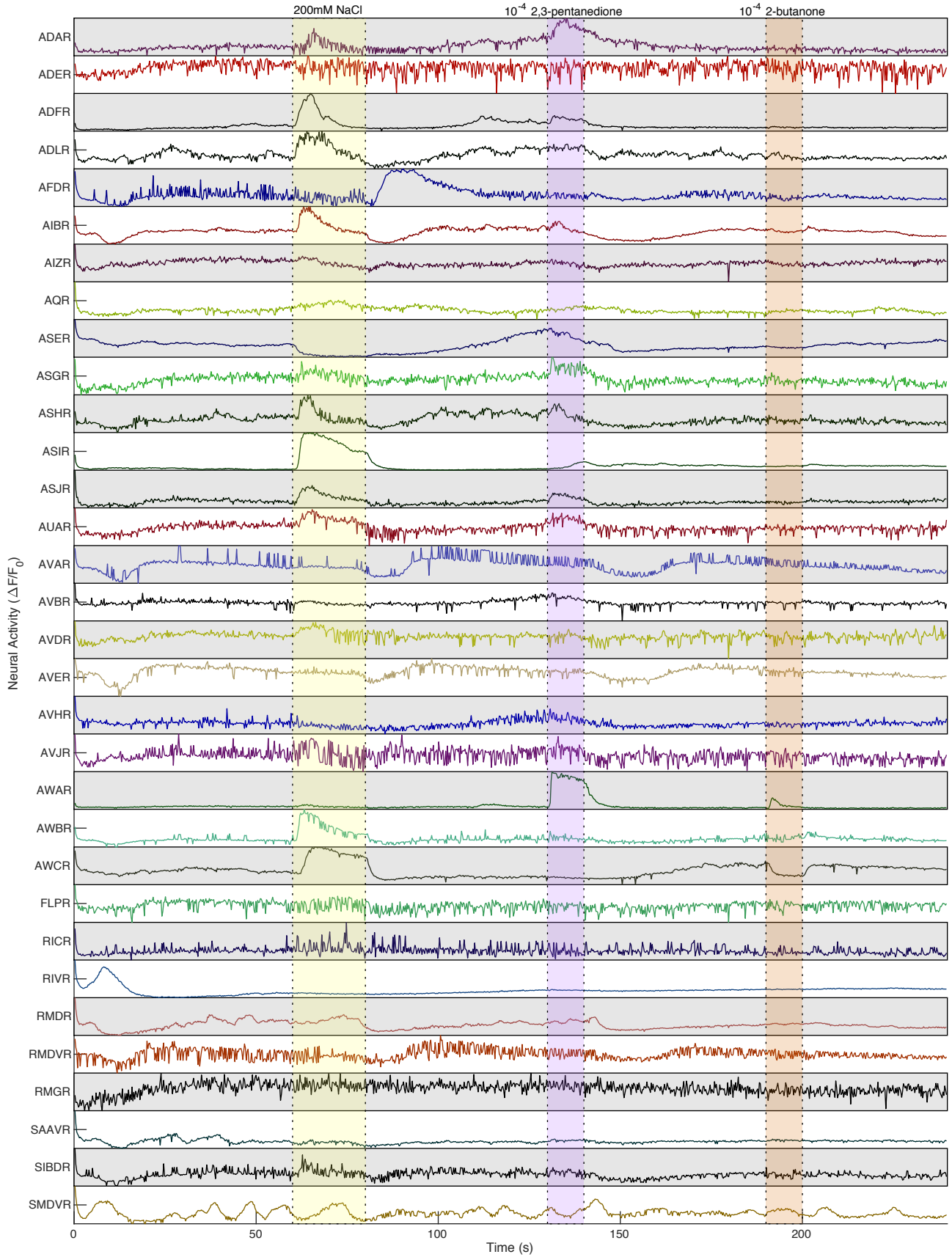

Ventral Ganglion

