Anterior Ganglion (Left)



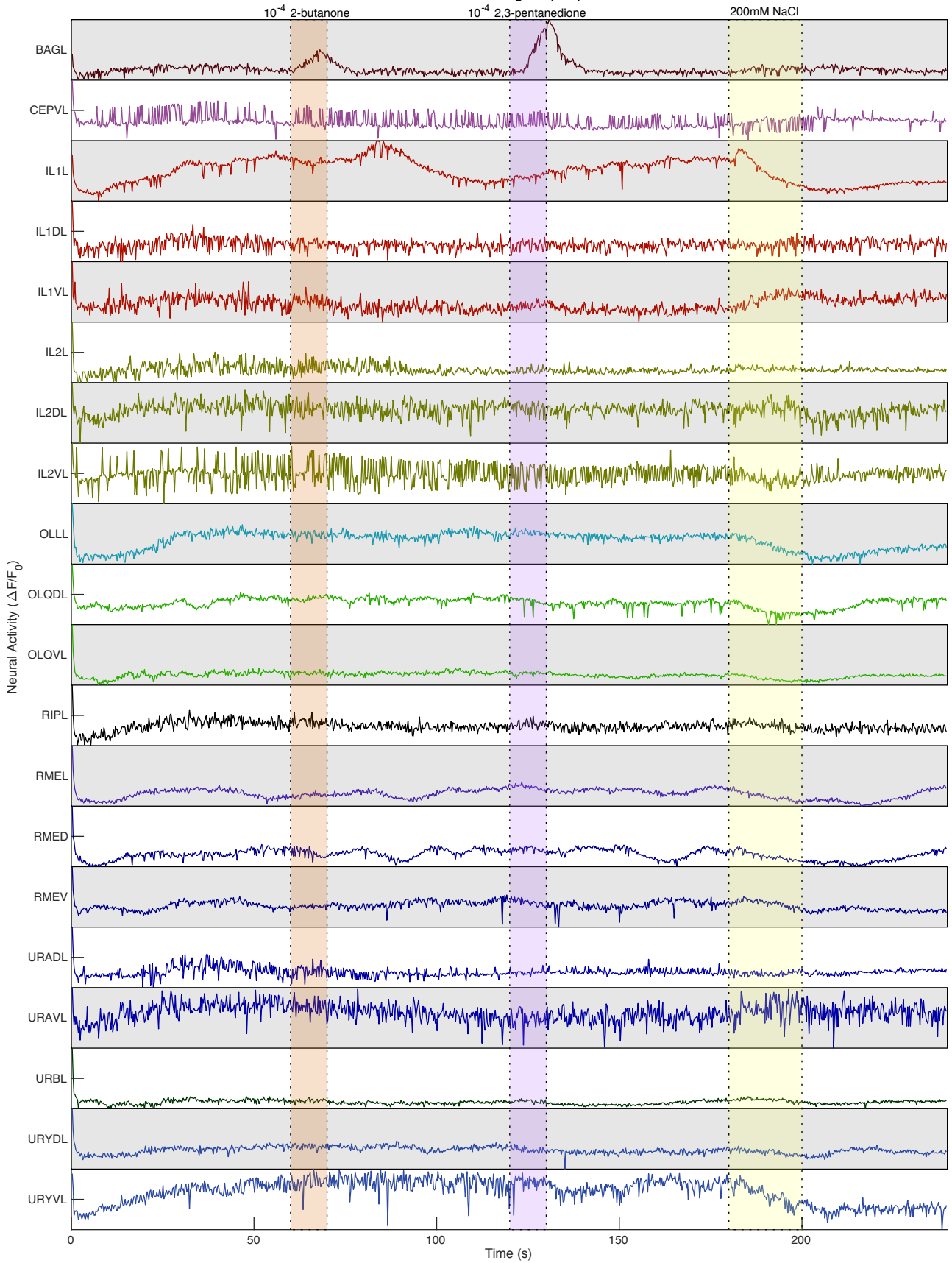

Anterior Ganglion (Right)

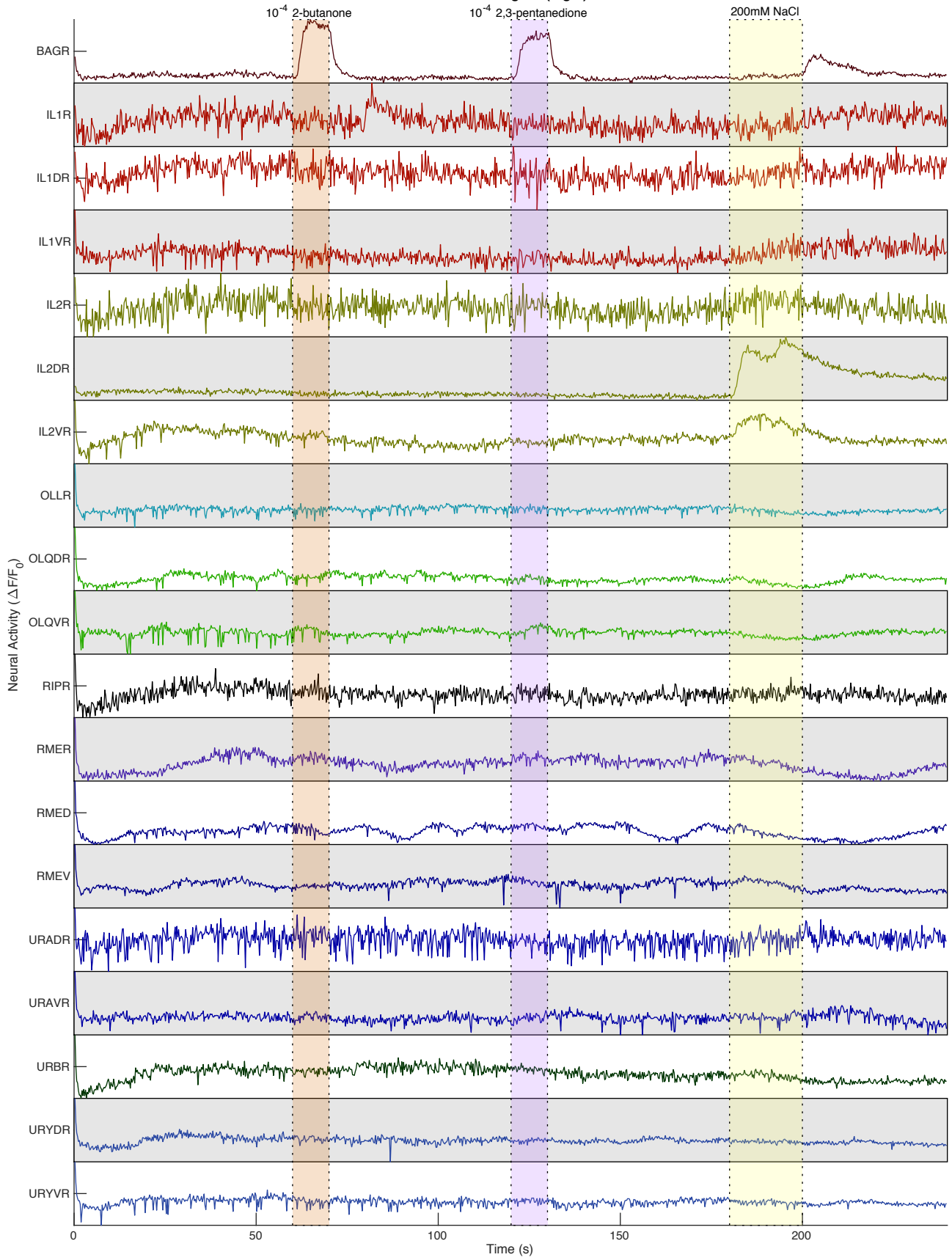

Dorsal Ganglion



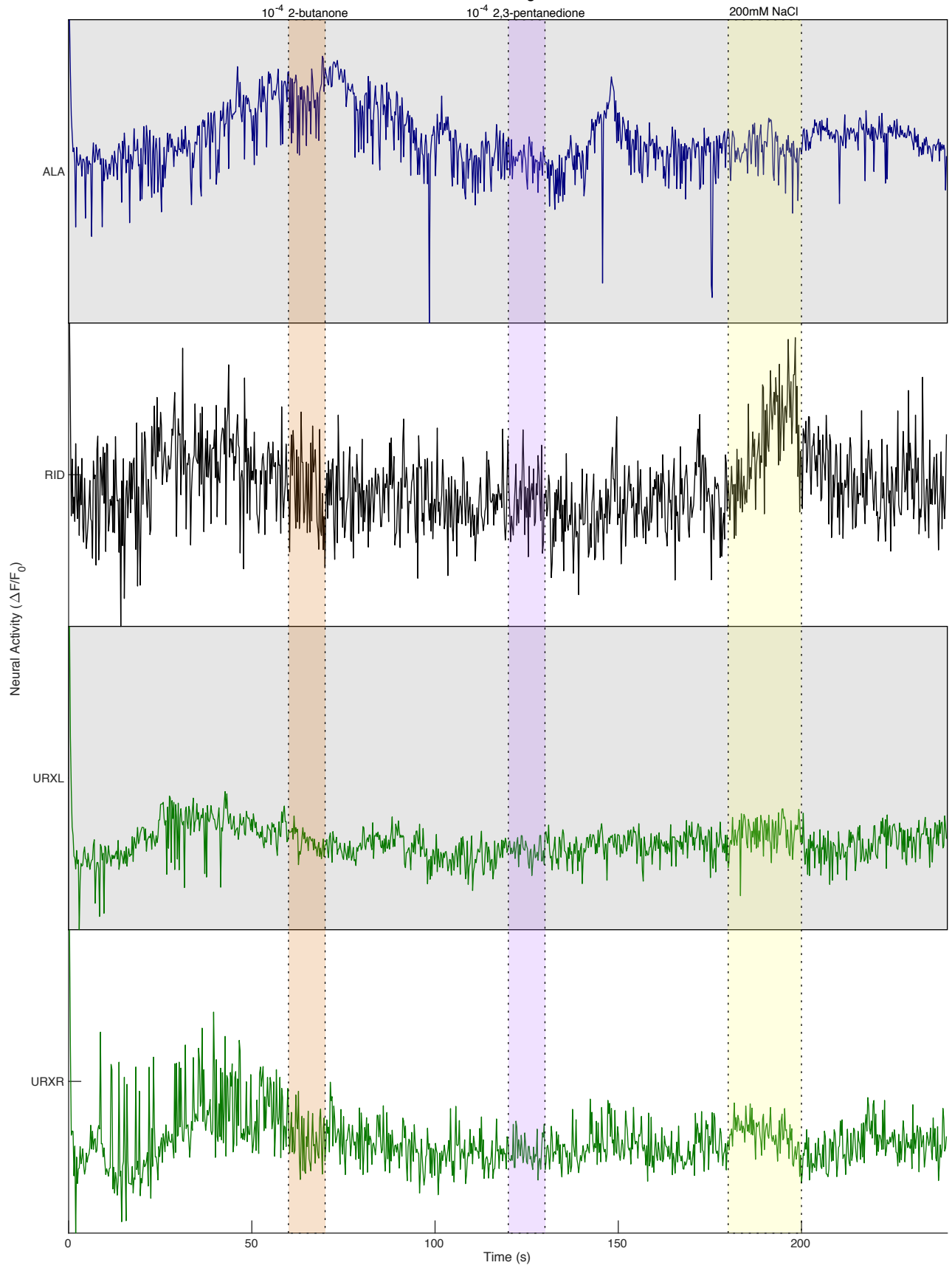

Lateral Ganglion (Left)







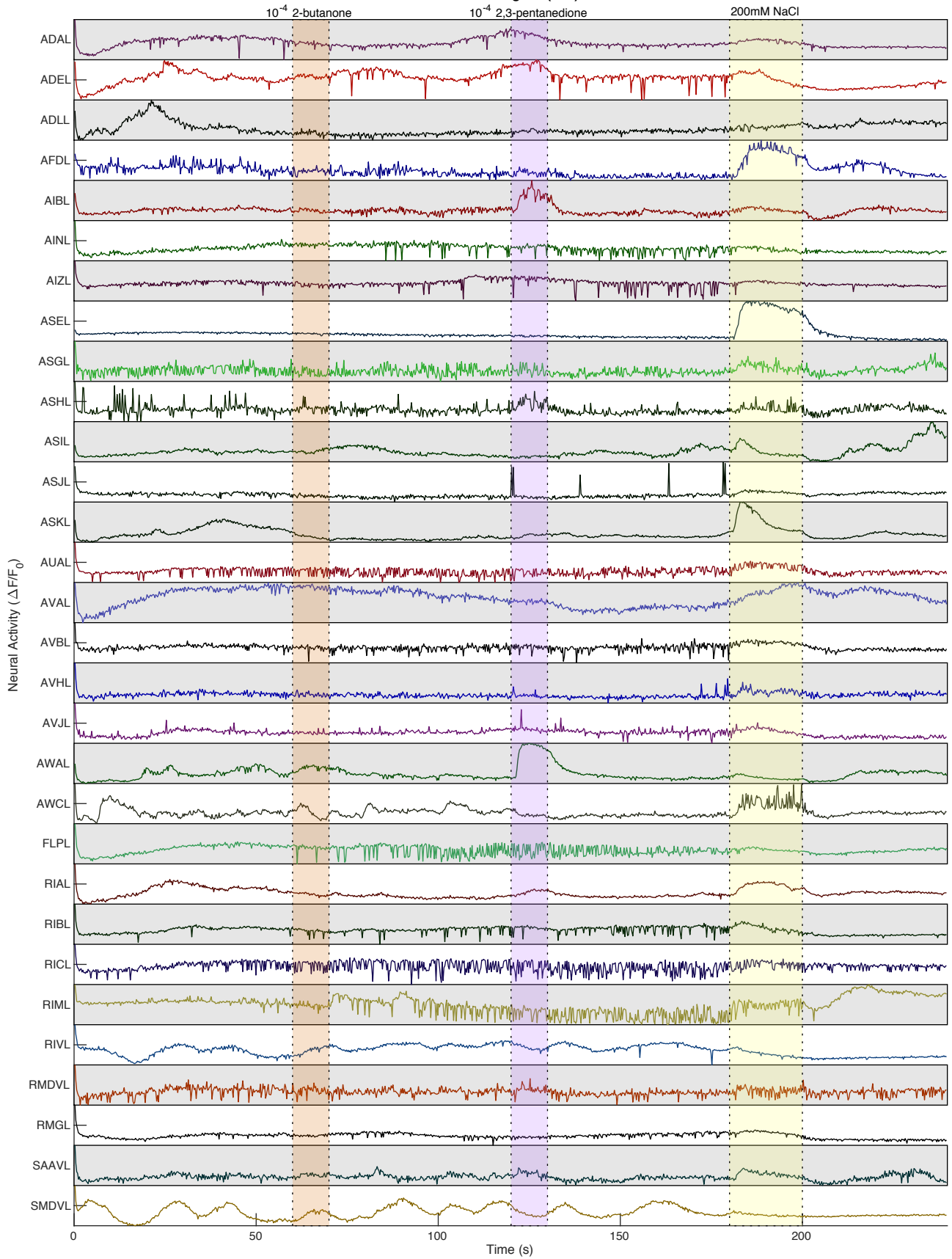

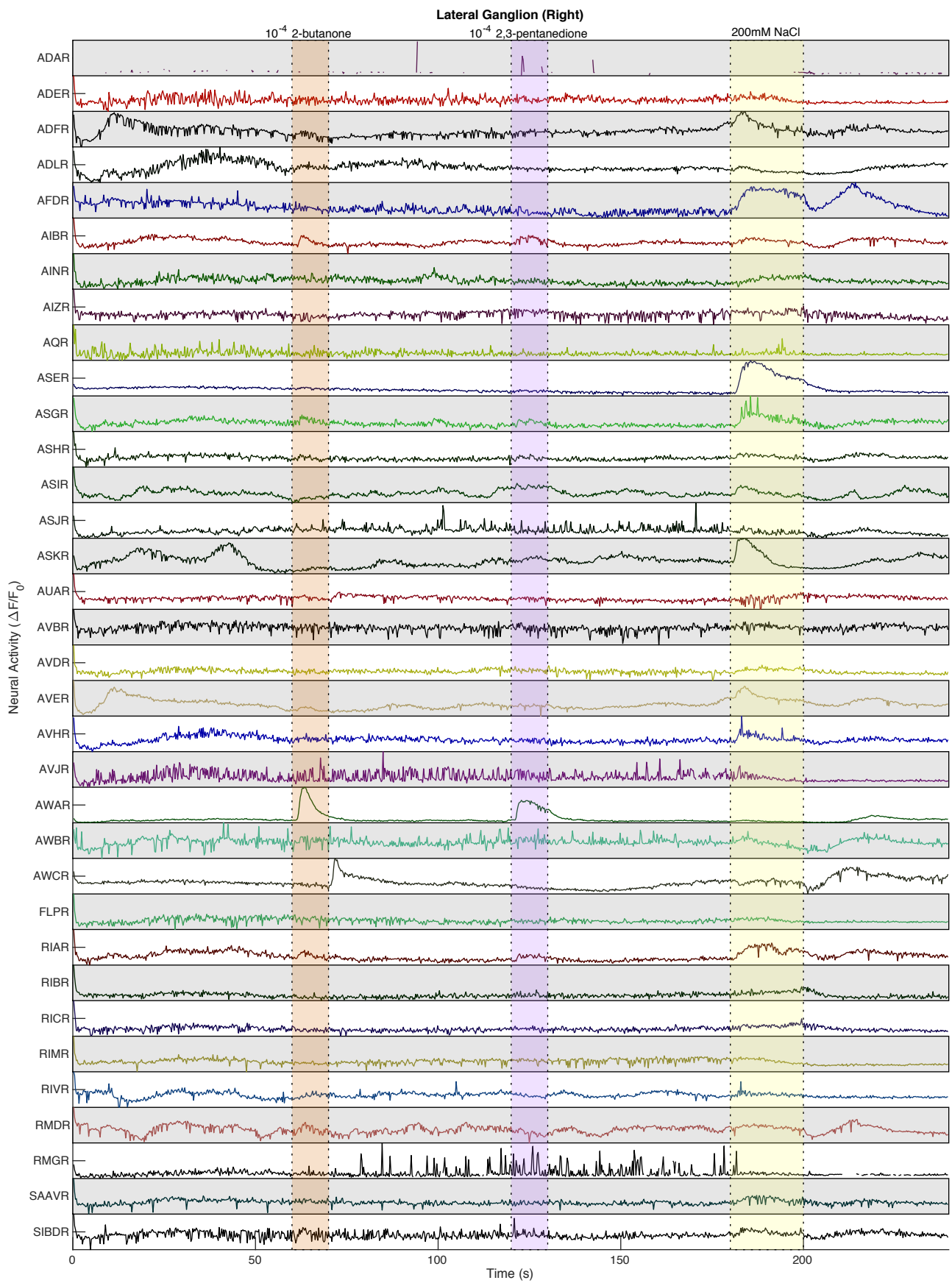

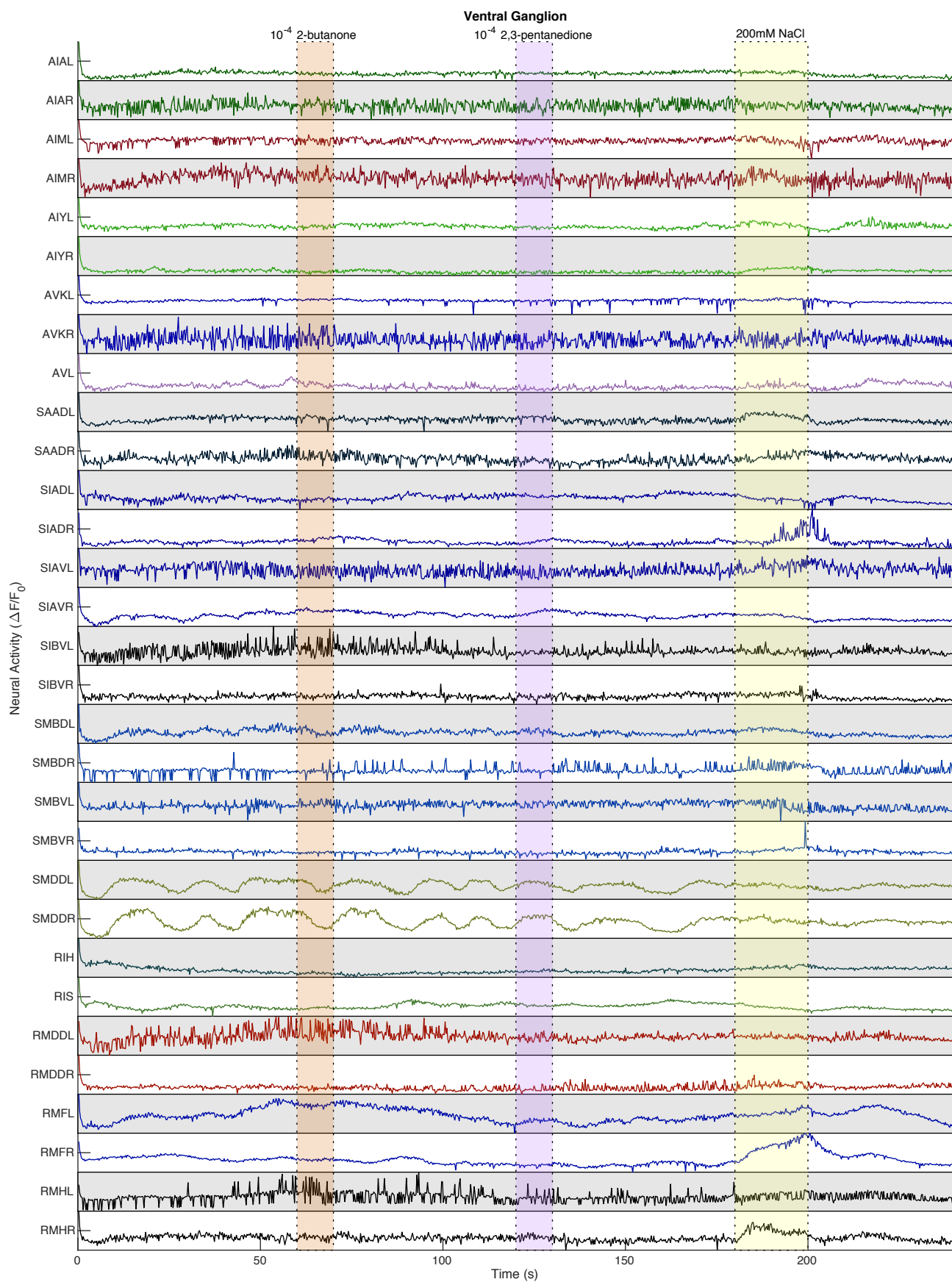

Retrovesicular Ganglion

